THE GROIN PAIN SYNDROME

Bisciotti Gian Nicola M Sc, Ph D.

Qatar Orthopaedic and Sport Medicine Hospital, FIFA Center of Excellence Doha.

Introduction

Groin pain represents a widespread problem in sport in both amateur and professional area. However, the terms "groin pain" should describe only the symptoms or a symptom, the pain in the groin area, a medical problem with still unclear pathophysiology. One of the reasons for this could be the anatomical complexity of the pubic area and the frequent overlapping of different pathology ⁽¹⁾. The term groin pain or pubalgia is according to some authors ambiguous, or at least simplistic and not suitable for the complexity of the medical issue in question. It is better defined as groin pain syndrome ⁽²⁾. Conversely to this lack of clarity, the groin pain syndrome has spread from a typical pathology of high-profile athletes into all levels of athletes. It currently affects mostly intermediate-level athletes, as their fitness levels for sport activity are often not suitable for its prevention, while the athletic load is high enough to favor its onset ⁽³⁾. The diagnosis of groin pain syndrome has been reported by Spinelli more than seventy years ago as a medical problem affecting fencers ⁽⁴⁾, and since then controversy and different conceptual interpretations started ^(5, 6).

Sport activities most at risk are represented in Europe by football and then, with less impact, by hockey, rugby and distance running ⁽⁷⁻¹⁶⁾. However, none of these publications relates the incidence of the injury to the number of licensed athletes into the various activities in question and most of these studies would be rejected if we follow the minimum criteria of a meta- analysis ⁽¹⁷⁾.

Etiology and clinical classification

Different entities of groin pain are classified according to the type of pathologic lesion and with symptoms that are reported by the patient. Very often an inaccurate diagnosis, leading to inadequate therapeutic interventions can further lead to a very debilitating medical problem, sometimes forcing the athlete to long suspension of sport activity.

In our view, this discrepancy of clinical judgments is mainly generated by the excessive overlapping of possible clinical entities. For example, some Authors ^(16, 18) identify from 15 to 72 cases of groin pain including mainly muscle and tendon pathologies (insertional tendinopathy, ectopic calcification, avulsions, hernia) but also bone and joint diseases such as stress fractures, osteochondrosis or osteonecrosis, infections, cancer, bursitis, nerve entrapment and pain of the visceral source.

Considering the importance of a correct diagnosis, the first step in this direction seems to adopt a correct and rational nosological framework. One of the most systematic, practical references derives from Brunet's ⁽¹⁹⁾ and from the Durey's and Rodineau's studies. ⁽⁹⁾. According to the experience of these authors, the groin pain in athletes refers to three different anatomo-clinical entities often associated as:

- i. Parieto-abdominal pathology, affecting the lower part of anterior abdominal muscles (external and internal oblique muscles and transverse muscle), fascia transversalis, conjoint tendon and inguinal ligament;
- ii. Adductor muscles pathology mainly affecting the adductor longus and pectineus muscle;
- iii. Pubic symphysis pathology.

Bouvard's theory ⁽¹⁾ is also interesting and worthy to note. These authors have proposed a revision of Brunet, Durey and Rondineau⁽⁹⁾classification and suggest a single disease presenting in four different clinical forms:

- i. The pubic osteoarthropathy affecting the pubic symphysis joint and the adjacent bone branches due to microtraumatic etiology. This needs to be differentiated from the rare infectious pubic osteo-arthritis ^(10, 20, 21). Sometimes bone modifications could be evident appearing in form of erosion, or as real "nail shots" sometimes with bone fragments. Occasionally erosions may occur in such marked and conspicuous manner to include in the differential diagnosis of neoplastic erosive osteopathy ⁽²²⁾;
- ii. The inguinal canal pathology with diagnosis initially formulated by Nesovic ⁽²³⁾, arbitrarily named "sports hernia" since in this case, a real hernia is not present ^(9, 24, 25). Although many authors report a high percentage (36 to 84%) of non-palpable hernias but with similar symptoms in the groin ⁽²⁶⁻³¹⁾. All painful symptoms caused by inguinal canal posterior wall anatomical defects are included in this category, i.e. localized weakness of fascia transversalis, an area where striated muscles are absent ⁽²⁴⁾. Pathology of the inguinal canal posterior wall can be confirmed by ultrasonography ^(32, 33); herniography has only historical significance since it is very invasive ^(11, 27, 28). Moreover, anterior wall inguinal canal lesions such as conjoined tendon or external oblique muscle tear should be considered ⁽³⁴⁾ as they may occasionally lead to ilioinguinal and iliohypogastric nerve entrapment ^(6, 17, 24, 30, 32). This group also includes external oblique muscle aponeurosis lesion, inguinal ligament and fascia transversalis lesions ^(14, 32, 35, 36, 37, 38).
- iii. Rectus abdominis insertional tendinopathy ^(9, 12,39, 40, 41);
- iv. Hip adductor muscles bone-tendon junction and muscle-tendon junction tendinopathy possibly complicated by obturator nerve entrapment ^(30, 42, 43).

Benazzo et al. ⁽⁴⁴⁾ proposed a similar clinical classification, especially in terms of nosological rationality and subdividing the possible clinical cases into three groups:

- i. Adductor and/or abdominal muscles insertional tendinopathies, occasionally associated with pubic osteoarthropathy, likely due to microtraumatic repetitive stress. The basic anatomical lesion is represented by an adductors muscle-tendinous unit sprain affecting in most cases the adductor longus, with a potential rectus abdominis involvement at level of its distal insertion. In this context it may also be associated with a secondary bone alteration at the pubic symphysis., According to the authors, this type of injury would be the most prevalent in football;
- ii. Abdominal wall lesions, especially the inguinal canal lesion as hernia, structural weakness of the posterior wall, and the conjoint tendon abnormalities;
- iii. The less common causes of groin pain, not directly linked to abdominal wall pathologies. These clinical situations defined by the authors with the term of "pseudo-pubalgia" include ileopsoas, quadratus femoris and obturator internus muscle strains or tears, nerve compression syndromes (especially affecting the obturator, ilioinguinal, femoral cutaneous, femoral, pudendal, iliohypogastric and genitofemoral nerve), abdominal muscles perforating branches compression, spinal nerves anterior roots pathologies. A condition included in this group, and relatively frequent in football, is the obturator nerve entrapment syndrome, with pathogenesis that, although not yet clearly defined, seems due to a fascia inflammatory

process which could cause an obturator nerve anterior branch involvement of its part over the adductor brevis muscle. Furthermore in this group there are bone lesions, such as the osteitis pubis, the iliac bones, femoral head stress fractures, pubic symphysis stress lesions, diastasis, osteochondritis dissecans, osteomyelitis and tumors.

However, besides the proposed three clinical classifications we can still find many authors that consider pubalgia as a "unique" clinical entity which is summarized in both inguinal canal pathology ^(14, 8, 37, 45), adductors muscles insertional tendinopathy ^(17, 46), or pubic osteoarthropathy ⁽⁴⁷⁾. As it has been pointed out in some studies ^(37, 48), it is very important to distinguish the so-called "true pubic lesions" directly affecting the pubic skeletal structure, and the "false pubic lesions" represented by the insertional tendinopathy, hernia, sport hernia and nerve entrapment. In addition, it should be noted that some authors ⁽⁴⁹⁾ do not agree with the inguinal canal diagnosis and consider that it is only associated with a more general groin pain framework. Inguinal forms relate almost exclusively to the male population, affecting football players in 70% of, the cases, followed by hockey players, rugby players and long distances runners ^(14, 2, 50). However other authors consider that the term groin pain or pubalgia should be used only for the parietal lesions and that all other forms should have a different and very specific nomenclature.

According to these authors^(2,49,51), all "no parietal forms" include:

- i. The rectus abdominis tendinopathy;
- ii. The adductor longus m., pectineus m. and gracilis m. tendon damages, and the adductor muscle belly lesions;
- iii. Ileopsoas muscle lesions;
- iv. Pubic osteoarthropathy;
- v. Pubic stress fracture;
- vi. Coxo-femoral pathologies;
- vii. Maigne's intervertebral syndrome, though with rare incidence.

Other authors also agree in some way to this clinical approach. According to Gilmore ^(14, 24), in case of symptoms that he described with the term of "groin pain disruption", it is possible to find simultaneously a conjoined tendon lesion, and its avulsion from the pubic tubercle, an external oblique muscle aponeurosis injury, or a dehiscence between the conjoined tendon and the inguinal ligament. In addition, in 40% of the cases there is an adductor muscles weakness.

According to Albers ⁽⁵²⁾, in 90% of the surgically treated groin pain cases, we can find a focal fascial protrusion called "bulging". In particular, there is often an abnormally high conjoined tendon insertion pointed out. For these reasons the author underlines the fact that groin pain is caused by a myofascial pubic-abdominal abnormality (Pubalgic Abdominal Myofascial Abnormality, PAMA). According to the theory that the term "pubalgia" is only used in cases of parietal disease, it is possible to find in bibliography a widespread consensus on the dominant factors in the pubalgia framework (i.e. inguinal canal widening, inguinal canal posterior wall weakness, groin pain disruption and PAMA).

In any case, given the "key concept" that the term groin pain, or pubalgia, represents only the description of a symptom or a cohort of symptoms and is not a diagnosis, speaking of "pseudo-groin pain" and/or "pseudo-pubalgia" represents a conceptual error. For this reason, currently the more rational clinical classification is, in our opinion, the one proposed by Omar et al ⁽⁵³⁾. It suggests a differential diagnosis of groin pain syndrome based on 37 major diseases, subdivided in 10 different categories (table 1).

Category 1: Visceral causes

Inguinal hernia Other abdominal hernias Testicular torsion

Category 2: Hip-associated causes

Acetabular labral tear and femoroacetabular impingement Osteoarthritis Snapping hip syndrome and iliopsoas tendonitis Avascular necrosis Iliotibial band syndrome

Category 3: Pubic symphyseal causes

Rectus abdominis strain Adductor muscle-tendon dysfunction Rectus abdominis–adductor longus aponeurosis tear Osteitis pubis

Category 4: Infectious causes

Septic arthritis Osteomyelitis

Category 5: Pelvic inflammatory disease

Prostatitis Epididymitis and orchitis Herpes infection

Category 6: Inflammatory causes

Endometriosis Inflammatory bowel disease Pelvic inflammatory disease

Category 7: Traumatic causes

Stress fracture Tendon avulsion Muscle contusion Baseball pitcher–hockey goalie syndrome

Category 8: Developmental causes

Apophysitis Growth plate stress injury or fracture Legg-Calvé-Perthes disease Developmental dysplasia Slipped capital femoral epiphysis

Category 9: Neurologic causes

Nerve entrapment syndromes (eg, ilioinguinal nerve) Referred pain Sacroiliitis Sciatic entrapment (piriformis syndrome) Hamstring strain Knee pain

<u>Category 10: Neoplastic causes</u> Testicular carcinoma Osteoid osteoma

Table 1: The differential diagnosis of groin pain in athletes proposed by Omar et al. ⁽⁵³⁾ (modified).

Injury mechanisms and predisposing factors

Intrinsic and extrinsic factors may predispose the athlete to the groin pain syndrome. Among the intrinsic factors, those receiving the greater consensus in literature ^(1, 10, 33,54, 55, 56, 57, 58, 59, 60) are:

- i. Hip and/or sacrum-iliac joint diseases;
- ii. Lower limbs asymmetry;
- iii. Lumbar hyperlordosis;
- iv. Functional imbalance between abdominal and adductor muscles, with a weakness of abdominal muscles compared to the adductors leading to their excessive stiffness or a weakness of both muscular groups, leading to a reactive contracture of adductor muscles;
- v. Excessive hamstring stiffness;
- vi. Adductor weakness;
- vii. Previous injury;

It is important to remember that some authors ⁽⁶¹⁾ proposed as intrinsic cause a core muscular weakness or a delayed onset of trasversus abdominal muscle recruitment.

Furthermore, there is an ongoing debate in literature regarding the age and/or sport experience as risk factors for groin injury ⁽⁶¹⁻⁶³⁾.

The extrinsic factors ^(19, 23, 41, 64, 65, 66) are:

- i. Inadequacy of sport equipment: a typical example in football is the use of cleats; too long on dry surfaces or too short on soft ground ⁽³⁾;
- ii. Inadequate pitch surfaces $^{(41, 64)}$;
- iii. Errors in training planification.⁽⁶⁶⁾.

Regarding the inadequacy of pitch surfaces we must make some important clarifications. A parameter which we must be carefully assess is represented by the interaction, in terms of mechanical constraint, between the pitch and the shoe. An interesting data in this regard comes from the American National Football League (NFL), which shows that the abductor tendinopathy would increase by 27% on the artificial turf pitches when compared to natural turf pitches ⁽⁶⁷⁾, although these data does not find further confirmation in the literature ⁽⁶⁸⁻⁶⁹⁾. Also some natural grass surfaces may be a risk factor for the onset of abductor tendinopathy. The association of hot climates and some types of grass having a particularly strong and deep root system create an excessive constraint between the shoe and the ground. Conversely, other types of grass with an insufficient radical apparatus , if used in cold climates would not be able to create a sufficient

mechanical constraint between the foot and the playing surface. Both situations could represent a risk factor for onset of adductor tendinopathy especially in athletes with pelvic instability ⁽⁶⁷⁾.

One of the sports where groin pain is most frequently is football ⁽⁷⁰⁾. Many technical movements in football may favor the onset of the injury: jumps, dribbling, cutting movements in general, takles performed sliding with abducted leg and adductor muscle contracted. These are factors that cause high stress on pubis symphysis, triggering a synergic mechanism between adductors and abdominal muscles ⁽⁴⁴⁾. Moreover, shooting and running performed on irregular surfaces represent other intense and abnormal functional stress factors ⁽⁷¹⁾.

In this context it is important to consider the Maigne theory ⁽⁷²⁾, based on the functional imbalance of the football players' column biomechanics. Specifically, this theory argues that football players are playing in a constant hyperlordotic gait which creates a conflict at the dorsal-lumbar spine level between the vertebral joints and genito-abdominal nerves, responsible for the groin region sensitive innervations. This theory could justify the high incidence of groin pain in football reported by different authors ^(73,74).

There is no strong evidence in literature supporting a causal association for any extrinsic or intrinsic risk factors and pubalgia onset. In effect, the majority of the studies are based on conjecture, expert opinion or case series.

Athletes affected by groin pain would most likely be subjected to a combination of excessive muscular contractions by abdominal and adductor muscles. Torsion and impact causing bone stress can occur during running, violent movement performed with poor muscle control (such as sprint, shoots, tackles, change of direction) and by mechanical constraints especially of torsion type at pubis symphysis level ^(12, 33, 64, 66, 75). The majority of authors agree that during normal activity the abdominal and adductor muscles have an antagonistic but biomechanically balanced function. In the case of groin pain there is no more muscle balance between the adductors and abdominals, with the adductor muscles being too powerful and the abdominals too weak, or with adductors being extremely stiff thus producing an abnormal tension in the pelvis with a negative impact on the pubis ^(19, 23, 37, 45, 58, 76, 77). Finally, the quadriceps muscle hypertonia would further aggravate this functional imbalance ⁽⁷⁷⁾.

It is important to underline the rectus abdominis and adductor longus origin from a common aponeurosis insertion at the periosteum of the anterior aspect of the pubic body, and their antagonist function during rotation and extension ⁽⁷⁸⁾.

Moreover, we must remember that also a force ratio less than 80% between adductor and abductor muscles has been identified as a potential groin pain risk factor ⁽⁴⁶⁾. Other authors found that the same deficit between extensor and the flexors trunk muscles force ratio could induce groin pain ⁽¹⁶⁾. Finally, other studies ⁽¹⁾ include poor proprioception among the predisposing factors. However, our therapeutic experience does not allow us share this hypothesis; in effect, both static and dynamic proprioception management reflect an extremely multifactorial control mode which makes it difficult to provide evidence in this specific field.

It is important to remember that six of the seven adductor muscles¹ are innervated by the obturator nerve and that their origin is in close proximity of the pubis. This allows them biomechanically to act in open kinetic chain as hip adductors and have an important stabilizing role in the closed

¹ There are seven adductor muscles; the closest to the surface are the pectineus. The adductor longus and the gracilis, the adductor brevis are located within the second layer. The adductor magnus is in the deep muscular layer. The pectineus muscle is innerved by the femoral nerve and the obturator nerve. The adductor magnus is innervated by the obturator nerve, or by the ischiatic nerve and the tibial nerve. The adductor longus and the adductor brevis are innervated only by the obturator nerve. In the gluteal region the muscles performing adductor functions are the obturator externus muscle innervated by the obturator nerve, the quadratus femoris muscle innervated by the ischiatic nerve.

kinetic chain. Not surprisingly, athletes affected by groin pain generally have significant concentric muscle strength in the lower limb muscles while, simultaneously presenting with a deficit of postural muscles strength ^(1,46).

Clinical and diagnostic examination

Symptoms of groin pain are bilateral in 12% of cases, affecting the adductor region in 40% of the cases and the perineal area only in 6% of the cases $^{(14)}$. The onset of reported groin pain symptoms is insidious in 2/3 of the patients and acute in 1/3 $^{(14)}$. The groin pain clinical framework is characterized by subjective and objective sympthomatology.

Subjective symptoms are mainly identified in pain and functional deficit ^(79, 80). The intensity of pain has highly significant variability and can range from a mere annoyance to acute pain. The intensity of which can even affect the patient's normal daily life activity, such as walking, dressing, getting out of bed or car and sometimes even preventing sleep. The painful event can occur during competition and/or training. It can already be present prior to exercise and disappear during warm up, reappearing later during activity or appearing after the exercise, while cooling down or even the morning after. In extreme cases symptoms can effectively preclude performance. Pain may radiate outwards and extend along the adductors and/or abdominal muscles in the direction of the perineum and the genitals. This generates possible diagnostic errors ⁽⁸⁰⁾. The functional deficit is obviously correlated with pain intensity.

From an objective point of view, the patient can complain of pain at palpation, resisted contraction and during stretching. In addition, clinical examination is based on several muscle tests based both on active contractions and passive and active muscle stretching ⁽⁸¹⁻⁸⁴⁾. Moreover, in this context, is important to observe how the patient moves, walks and undresses ⁽⁸⁵⁾.

Imaging

Radiological investigations can help in groin pain syndrome diagnosis. Pelvic X-rays highlighting the pubic symphysis are always advisable to rule out possible bone erosion, pubic branch dysmetry, osteoarthritis (also frequent in young subjects), hip joint pathology and especially tumors or avulsion fractures ⁽⁸⁶⁻⁸⁸⁾. It is important to emphasize how through a dynamic X-ray made in alternating monopodalic support, the so-called "flamingo views" (figure 1), when a vertical offset greater than 3 mm between the pubic horizontal branch is found we can make the diagnosis of symphysis instability ^(45,89,90). Musculo-skeletal ultrasound (US) finds its indication in inguinal hernia suspicion. It can highlight edema areas, hematomas (in case of muscle-tendon tears), myxoid degeneration areas, chondral metaplasia or metaplastic calcification and fibrosis ^(31,91) with the advantage of having the possibility of being carried out in dynamic conditions. This highlights muscolofascial movements and, in particular, inguinal bulging (inguinal canal posterior wall weakness). However US currently falls short in the identification of inflammatory and degenerative bone processes.

Nuclear bone scan is a highly sensitive but, non-specific tool. Every type of symphysis bone lesion of traumatic, tumoral, or infectious etiology would lead to an increased uptake activity at symphysis level ^(31,92,93). However, a previous uptake that normalizes after conservative treatment is an important factor which may play a role in making a decision for possible return to sports activity ^(92,94; 95).

Magnetic Resonance Imaging (MRI) is considered the gold standard examination providing detailed information concerning both bone and insertion structures ^(8, 31, 87, 90). An MRI groin pain specific protocol should include sequences covering the entire bony pelvis as well as higher resolution sequences dedicated to the pubic symphysis region. A relatively outperformed model like a 1.5

Tesla MRI unit is an adequate instrument to generate hight quality images of the pelvis, while a 3 Tesla scanner can offer indubitable advantages in signal and resolution but is also prone to generate more imaging artifacts ⁽⁹⁶⁾. Images must be acquired in standard coronal, sagittal and axial planes, however is important to underline that coronal oblique imaging plane performed along the anterior margin of iliac crest is a very important sequence for optimal assessment of the rectus abdominis / adductor longus common aponeurosis at the pubic level ⁽⁹⁷⁾. Some Authors proposed the use of intravenous contrast but its use generally adds little in the identification of lesions and a non-contrast protocol at 1.5 Tesla can be considered standard ⁽⁵³⁾.

One of the most important advantages in the use of MRI for the assessment of patients affected by groin pain is represented its hight sensitivity for a wide array of both musculoskeletal and visceral lesions that may concur to the symptomatology. In effect is not uncommon to discover an unsuspected lesion with pelvic MRI. For these reasons is important to include in MRI protocol several large field of view sequences covering the entire bony and visceral pelvis even if there is a strong suspicion for a simple pubic symphysis lesion. In fact, it is not uncommon that the groin pain is caused by bursitis, benign and malignant soft tissue tumors in various location around the pelvis, visceral pelvis sources such endometriosis and inflammatory bowel disease , osseous injuries such stress fracture, primary osseous tumor such as osteoma osteoid or scarring and fibrosis related to prior herniorrhaphy. With a deep MRI evaluation protocol the majority of these lesions should be observed or at least suspected ⁽⁹⁸⁾.

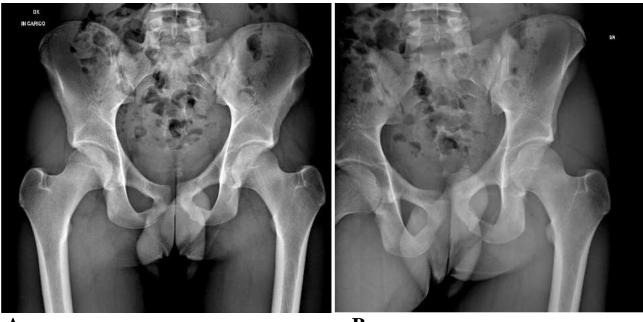



B

Figure 1: a double stance x-ray (A) compared to a dynamic flamingo views x-ray (B) made in alternating single stance support (in this case in single right stance). The subject, a professional football player 25 years old, shows a vertical offset greater than 3 mm between the pubic horizontal branch that allows us to make the diagnosis of symphysis instability.

Rehabilitation and treatment strategy

Type of exercise and the progression of work plane

Concerning the type of exercise, the study with the strongest evidence considers strengthening exercise as the main component of the work plan ^(81, 99,100). Target muscles involved are the adductor, abductor, hip flexor and deep and superficial abdomen muscles. The progression begins with isometric contractions, continues with concentric and eccentric exercises, reaching the functional standing position. This is to be as similar to those required by the athlete's specific sport activity during the last stage of the rehabilitation protocol. Isokinetic exercises should also be present throughout the protocol. Holmich et al. ⁽⁸¹⁾ used a predetermined graduated exercise protocol, while many researches adopt the following criteria for exercises progression:

- i. Absence of pain during exercise;
- ii. Full acquisition of functional control;
- iii. Ability of performing functional exercise or a predetermined number of repetitions.

The available evidence suggests that strengthening exercise represents an important component in an effective work plane. However, variability between the different protocols in terms of the muscle concerned do not allow for a conclusion to be reached on the specific target muscle group ^(81, 99, 100). Conversely, research shows a uniformity of exercise progression from the isometric modality to be completed by sport specific functional standing positions.

The intensity, the frequency and the duration of exercise

To the best of our knowledge, only one reliable study may be found in the available literature providing enough detail concerning intervention frequency and duration of exercise ⁽⁸¹⁾. This study suggests a work plan of 90 minutes of strengthening exercises for the hip and abdominal muscles to be performed three times per week for an overall duration of 8–12 weeks. According to this research, the outcome is good, allowing the athlete to return to sport activities without groin pain. The duration of conservative treatment is between a minimum of 2-3 weeks ⁽¹⁴⁾, to a maximum of 6 months generally ⁽¹⁰¹⁾. The majority of authors agree on a duration of around 6 months ^(23, 95, 102, 103, 104, 105, 106). In summary, it is clear that the variation in duration of rehabilitation work plans used reflects the variation in the severity and multifactorial characteristics of groin pain.

Therapeutic interventions

In essence, the majority of studies report the use of one or more co-intervention, from manipulation techniques and massage ⁽¹⁰³⁻¹⁰⁶⁾, anti-inflammatory ^(18, 99, 101, 102, 107), to corticosteroid medication ^(59, 108, 109). Some studies included jogging, running and cycling as co-interventions ^(57, 99, 100, 106). Furthermore, some studies underline the importance of physiotherapist supervised exercise programs ^(57, 100, 104).

Surgical treatment

As previously discussed, groin pain may be caused by several pathologies responding to conservative therapy. However, if conservative therapy fails then a surgical option must be

considered. In this final section we will briefly describe the most common diseases requiring such treatment.

Inguinal hernia

Athletes are susceptible to inguinal (direct and indirect) hernias like the general population and sometimes even more, especially in sports like weightlifting. However, in athletes direct hernias are more frequent ⁽¹¹⁰⁾. Real-time dynamic US during a provocative maneuver, such as Valsalva, may help visualize a subtle hernia possibly causing symptoms only during sport activity and otherwise difficult to detect. The risk of complications such as bowel incarceration and strangulation is not an issue in this case, it is impossible to participate in sports due to pain. This is why in most cases posterior wall weakness of inguinal canal are surgically repaired ⁽¹¹¹⁾.

Even though surgical treatment is successful in the large majority of cases, one should bear in mind the possibility of surgical complications. In some cases the inability to achieve prior levels of athletic performance ⁽⁵³⁾. It has been proposed that this variability in surgical repair outcome is occasionally due to the increasing stabilization of the pubic region because of progressive fibrosis ⁽⁵³⁾. However, patients with inguinal hernia have little chance of success with conservative treatment ^(53, 112). After herniorrhaphy, an average of 87% of the athletes have a positive outcome and are able to return to full and unrestricted athletic activity in 4 weeks or less ^(30, 112, 113).

Sports hernia

Sports hernia also known as sportsman's hernia, athletic hernia, incipient hernia, represents a difficult clinical problem ⁽¹¹⁴⁾.

The diagnosis of sports hernia is formulated when no inguinal hernia is found, but there is persistent inguinal pain during sports activity. The symptoms resemble a hernia and are present only during sport. We must also point out that some authors underline that sports hernia is often associated with femoro-acetabular dysplasia and / or femuro-acetabular impingement⁽¹¹⁵⁾.

There also is no hernia present on physical examination and ultrasound, hence the term sports hernia (figure 2) Sports hernias rarely improve without surgery ^(11, 116, 117, 118, 119, 120) and surgical repair should be considered when conservative treatment over a period of 6 to 8 weeks has failed,. Careful examination has to additionally exclude other potential pain sources ^(114, 121).

Some authors propose laparoscopic repair with prosthetic mesh ^(122, 123). This "tension free" technique involves placing prosthetic material suitably shaped, non-absorbable and biocompatible. This acts as mechanical reinforcement of the abdominal wall ^(122, 123). However, the mesh has no elasticity, creates more scar tissue and mesh related complications can occur years after surgery. Another laparoscopic method used in treatment of sport hernias is inguinal release procedure ⁽¹²⁴⁾. After laparoscopic repair, the recovery before full return to competition is generally between 2 to 8 weeks ^(112, 117, 121, 125, 126, 127, 128, 129, 130).

Some authors prefer open surgical inguinal repair: Shouldice repair, Maloney–darn or Bassini with or without adductor longus tenotomy, or only the "minimal repair" of the weak area of transversalis fascia ^(14, 131, 132). In a meta-analysis study ⁽¹²¹⁾ the authors found that the period of time to return to sport is on average 17.7 weeks for patients who underwent open approaches and 6.1 weeks for laparoscopic repairs. Several authors underline mesh-related complications such as infections with chronic groin infection and fistula formation. These complications sometimes require mesh removal ⁽¹³³⁾, or cause mesh migration and penetration into the bladder or bowel ^(134, 135). In addition a foreign body reaction with decrease of arterial perfusion and testicular temperature ⁽¹³⁶⁾ accompanied by secondary azoospermia may occur. ^(136, 137).

It is interesting to note that Muschaweck et al. ^(114,132) after previously utilizing the Shouldice repair under local anaesthesia for years, in 2000 developed a new surgical technique called the "Minimal Repair Technique". The aim of this surgical intervention was to stabilize the posterior wall by a tension-free suture without the use of a prosthetic mesh and by repairing only the weak spot of the transversalis fascia. The authors chose to avoid the use of a prosthetic mesh to allow the athlete's full elasticity and muscle sliding between the abdominal muscles after surgery ⁽¹¹⁴⁾. According to some authors, opinions regarding this technique apart from avoiding prosthetic mesh insertion have several advantages. These include general anesthesia is not required, less traumatisation and a lower risk of severe complications. The authors underline a quicker resumption of sports activity following this surgical technique compared to the laparoscopic or open surgery with mesh insertion. They report that on average their patients resumed moderate training after 7 days and felt complete relief of pain after 14 days. Return to full activity was achieved after 18.5 days ⁽¹¹⁴⁾.

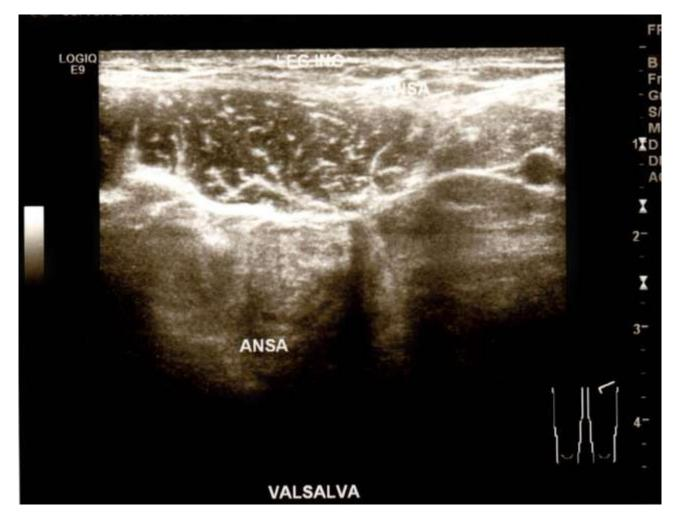

Figure 3: left inguinal ultrasound in a professional footballer 27 years old that shows a modest pre-hernial area with about 8 mm of intestinal loop in correspondence to with the weak zone. This situation is pathognomonic for sport hernia.

Adductor tendinopathy

With the increase of knowledge of the pubic symphysis complex anatomy the incidence of isolated adductor tension lesion has seemingly decreased ⁽⁹⁷⁾. In any case adductor tendinopathy is one of the most common causes of pubalgia in athletes and his most often associated with either rectus abdominis / adductor longus aponeurosis lesions or mid line pubic plate lesions (i.e lesions originate at the midline of the pubis and propagate either unilaterally or bilaterally, also called "midline core

muscle injuries"). One of the main causes for athletic pubalgia is the imbalance between the abdominal and hip adductor muscles, with the abdominals to weak or the adductors too strong ⁽⁵⁾. Adductor tendinopathy is frequently related to an adductor longus overuse or to its aponeurotic injury ⁽¹³⁸⁾. A vast majority of patients respond positively to conservative treatment, both in case of overuse tendinopathy or in muscle-tendon injury. There are not many scientific papers on failed conservative treatment on chronic adductor-related groin pain $^{(139)}$. Adductor tenotomy is proposed for cases non-responsive to conservative treatment $^{(5,138, 139, 140, 141)}$. The criteria for surgery is a history of long standing (ranging from 3 to 48 months according to various authors) and of distinct pain at the origin of the adductor longus muscle, refractory to conservative treatment. The operation is performed by releasing the anterior ligamentous fibers of the adductor longus while keeping the fleshy part of the muscle intact on the deep aspect, thus minimizing the loss of adductor strength after surgery and constituting a template for future regrowth of the tendon. In the patients undergoing tenotomy is measured in average a 10% post-operative strength reduction which does not results in any obvious functional or speed limitation because other muscles in the adductor group, namely adductor brevis, adductor magnus and pectineus, take over adductor longus function $^{(142)}$. In the reported studies $^{(131, 138, ,139)}$, the subjects returned to competitive sport after 19.8 weeks (range 27-14 weeks). The cited studies report that following surgery, 70.6% of the subjects (range 90-62%) performed sport activities at the same level, 24% (range 32-9%) at a reduced level and 5% had to stop sport activities altogether. It is interesting to note that some authors associate the adductor tendon release to a pelvic floor repair (46, 143).

Surgically treated adductor acute tears are rarely described in scientific literature. We could find only one study ⁽¹⁴⁰⁾ reporting three cases of acute proximal adductor longus insertional tear repaired with anchor sutures and followed by post-operative rehabilitation. The patients followed in this study resumed their full sport ability after five, six and seven months, respectively.

Osteitis pubis

Osteitis pubis is a common medical problem in soccer players, long-distance runners and hockey players. In terms of etiology, the main risk factor is believed to be pubic symphysis instability ⁽⁵³⁾. This causes a chronic, repetitive shear and an imbalanced tensile stress of the muscles inserted on the pubic symphysis. This biomechanical alteration can cause an inflammatory response with osteitis and periostitis.

Normally, from a radiological point of view, into the MRI pubic symphysis evaluation any subchondral bone marrow edema, bony sclerosis, cystic or osteophytic formation is termed osteitis pubis. This type of assessment is not entirely correct. In effect, a true active osteitis pubis should include at least an element of subchondral bone marrow edema (often asymmetric) spanning the pubis joint anterior to posterior on axial fat-suppressed sequence (figure 3). This bone marrow edema extending into the antero-posterior totality of pubic rami should be distinguished from subenthesial marrow edema at pubic tubercle level sometimes present in a rectus abdominis and/or adductor longus tendinopathy without osteitis pubis at the symphysis ^(97,144). It is in any case important to note that osteitis pubis is strongly associated with rectus abdominis and/or adductor longus tendinopathy ⁽⁹⁷⁾. Osteitis pubis is normally a "self-limiting" disease and requires a lengthy treatment of 12 months duration on average ⁽¹⁰⁷⁾. The management is initially conservative with physical rehabilitation, NSAID and/or steroid injections. The historical surgical treatment options were symphysis curettage and arthrodesis and are now abandoned by the majority of surgeons. This is due to the lack of results and frequent side effects. In most cases adductor tenotomy/surgical abdominal strengthening is reserved for the subjects with symptoms non-responsive to conservative treatment t^(53, 109).

In any case is important to note that for some authors ⁽¹⁴⁵⁾ "osteitis pubis" is a vaguely defined diagnosis. Osteitis pubis is a term originally used to describe an infection at pubic bone at

symphysis joint level. In effect, the osteitis pubis characteristic radiologic findings, i.e widening of the symphysis, bone resorption and sclerosis along the pubis rami, can often be found also in athletes without groin pain. This could be explained by the fact that groin straining sport activity, such for example football or ice hockey, increase the shearing forces at the symphysis joint level. The high stress level in the symphysis might thus lead to these radiological signs, therefore indicating an increased mechanical load at joint level rather than pathology. Hölmich ⁽¹⁴⁵⁾ compares this situation with a knee joint effusion: this is in itself not an injury but a result of an overused or injured knee and therefore is not a diagnosis in itself. Especially concerning the bone marrow edema is possible that this one in athletes represents a normal sign of bone remodeling, which may become symptomatic once loading exceeds a certain threshold. According to the Authors, for these reasons, the term "osteitis pubis" should not be used as a specific diagnosis in case of groin pain, unless an infection is present in the pubic bone. In effect, the term should be used to describe "osteitis pubis like" radiological changes at symphysis joint level.

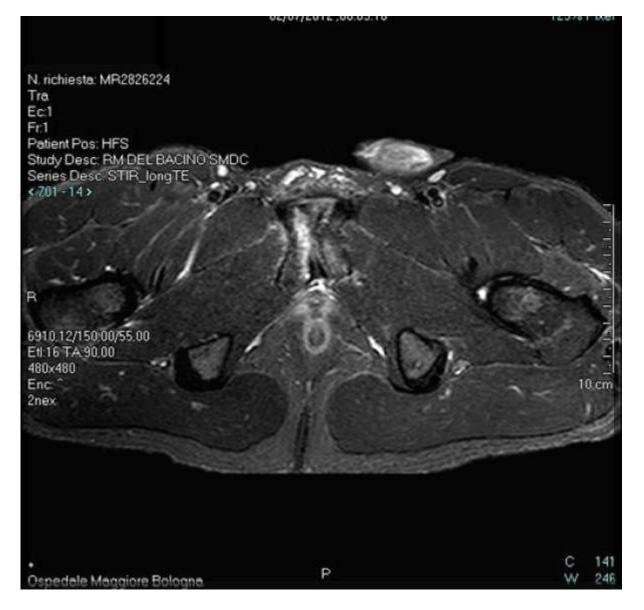

Figure 3: MRI axial STIR that bone marrow edema extending to the whole surface of the right pubic branch in a professional footballer player 27 years old. This bone marrow edema extending into the antero-posterior totality is of pubic rami is pathognomonic for osteitis pubis and should be distinguished from sub-enthesial marrow edema at pubic tubercle level sometimes present in a rectus abdominis and/or adductor longus tendinopathy without osteitis pubis at the symphysis.

Hockey goalie-baseball pitcher syndrome

This unusual syndrome is caused by an epimysial or myofascial herniation of the adductor longus muscle belly. It occurs several centimeters away from the site of its pubic attachment ⁽¹⁴³⁾. The etiology of myofascial herniations in hockey goalie–baseball pitcher syndrome has not been established. However, several authors suggest a relationship with chronic repetitive stress at the level of neurovascular penetration ⁽¹⁴⁶⁾. The treatment for chronic pain is surgical epimysiotomy and debridement ⁽¹⁴⁷⁾.

Acetabular labral tear

Generally, hip pathology may cause groin pain due to synovitis, osteoarthritis, intra-articular loose bodies and tears of the ligament teres. The most common problems are acetabular labral tears ⁽¹⁴⁸⁾. The anterior-superior part of the labrum is poorly vascularized and for this reason it is susceptible to injuries, particularly during hyperextension and external rotation ^(148; 149). Dance, golf, hockey and soccer are sports associated with a higher incidence of hip injuries ⁽¹⁵⁰⁾.

Labral tears are initially managed conservatively with rest and NSAID therapy. Subjects with persistent symptoms often require labrum surgical debridement. During the operation, the surgeon might decide to also correct other morphologic abnormalities of the acetabulum or the proximal femur predisposing the patient to femoro-acetabular impingement. This will prevent progressive cartilage loss and osteoarthritis ^(151, 152).

Hip arthroscopy is both a diagnostic (gold standard) and therapeutic tool, although it is technically more difficult than arthroscopy of other joints such as the knee or shoulder. During this procedure to access the hip joint it is necessary to distract the hip for approximately 10–15 mm. This traction may cause several complications such as neuropraxias ⁽¹⁵¹⁾. In a number of other case series arthroscopy has shown to provide benefit in recent traumatic labral injury ^(153, 154, 155). It is also important to note that the often disappointing chronic hip pain is probably due to degenerative change and chondral lesions of the acetabulum ^(156, 157).

Internal snapping hip

The internal snapping hip or coxa saltans may be an occasional cause of pain in the anterior part of the hip and in the inguinal region. This pathology is characterized by a typical snapping sensation frequently accompanied by a snapping sound that the patient adverts when the tendons near the hip joint pass over an osseous protuberance. The internal snapping hip may be of extra-articular or intra-articular source. The internal snapping hip is defined as extra-articular when it is caused by the snap of the iliopsoas tendon over the iliopectineal eminence, at level of the anterior region of the hip. The slippage and the resulting "snap" of the iliopsoas tendon occurs usually when the subject passes from a position of flexed, abducted and externally rotated hip to an extended adducted and internally rotated position. When this situation is chronically repeated can give rise to a iliopsoas tendonitis and bursitis ⁽¹⁵⁸⁾. Conversely, the intra-articular internal snapping hip is caused by acetabular labrum lesions or articular cartilage lesions that may be interposed between the surface of the femoral head and the surface of the acetabulum during hip motion. A further cause of intra-articular internal snapping hip can be represented by the presence of loose bodies within the joint such as cartilaginous fragments and / or calcifications ⁽¹⁵⁸⁾. The conservative treatment consists of, pain control with NSAID therapy and/or corticosteroid injections in cases of bursitis; iliopsoas muscle stretching is also recommended ^(158, 159). Surgical lengthening of the iliopsoas tendon (in extra-articular internal snapping hip) or cartilage repair and / or the removal of loose bodies (in intra-articular internal snapping), occasionally are necessary in patients that do not respond to conservative treatment (149).

Osteoid osteoma

Osteoid osteoma is a benign bone tumor usually observed in subject between the ages of 5 and 30 years. Usually it is most common in the long bones, especially in the femur and tibia. It can also involve the pubic bones where it may cause groin pain ⁽⁵³⁾. Total removal of the osteoid osteoma generally results in a complete resolution of symptoms, while its partial removal may lead to recurrent symptoms ^(160, 161).

Nerve entrapment

The groin and upper thighs, sensory and motor innervations are provided by several nerves including the obturator, femoral, iliohypogastric, genitofemoral, ilioinguinal, and lateral femoral cutaneous nerves. An entrapment of any of these structures may cause groin pain ^(49, 59, 157). Using the example of obturator nerve, its entrapment may be caused from a fascial thickening of the adductor compartment, or a "mass effect" caused by an obturator hernia, a pelvic fracture or an acetabular paralabral cyst ^(42, 53, 162). Femoral nerve entrapment may be caused by some surgical procedures such as hip arthroplasty, herniorrhaphy or abdominal hysterectomy ⁽¹⁴⁴⁾. While the ilioinguinal and genitofemoral nerves entrapment can be observed after abdominal surgery in blunt trauma or in muscle hypertrophy ⁽¹⁴⁹⁾. If the nerve entrapment is suspected elimination of symptoms by local anesthetic infiltration and nerve conduction studies can be considered.

The treatment of nerve entrapment syndromes often requires a surgical solution normally consisting in debridement of the perineural scar tissue or division of constricting fascia ⁽¹⁴⁹⁾.

Return to play

At the beginning of this chapter we pointed out that the "key concept" in the diagnosis, and therefore the treatment, of groin pain is that the term "groin pain" does not represent a diagnosis but only a symptom, or better a cohort of symptoms. For this reason it is clear that is not possible to generalize regarding the time to return to sports after conservative or surgical treatment. Besides the fact that every sporting activity must be assessed according to the specific imposed functional demands, the recovery times and the therapeutic program are obviously dependent from the groin pain etiopathogenesis. Furthermore it is clear that, independently from the groin pain etiopathogenesis, is extremely important adopt a strategy which allows to reduce to a minimum the risk of recurrence. In general, we can say that a correct balance of muscle forces acting on the pelvis in addition to an adequate strength of the core muscles may represent the principal strategy to adopt. However, to date, in literature are still lacking good evidence studies that may indicate both the effectiveness of a preventive strategy or the means most indicated to its development.

Conclusions

The athlete's pubalgia is an interesting and controversial subject of discussion, especially regarding therapeutic management, either conservative or surgical.

It is very important to underline the enormous importance in this field for proper and early diagnosis. Only after having diagnosed precisely the etiology is it is possible to refer the patient to the most appropriate type of treatment. For this reason clinical

examination should be supported by appropriate imaging studies which help the treating specialist in reaching a diagnosis. Conservative treatment, where it is recommended should follow clearly defined intervention criteria in relation with the patient's functional progress and in full respect of the pain reported by the subject.

References

- 1. Bouvard M., Dorochenko P., Lanusse P., Duraffour H. La pubalgie du sportif- stratégie thérapeutique. J Traumatol Sport. 2004; 21:146-163.
- 2. Vidalin H., Neouze G., Petit J., Brunet-Guedi E. Prise en charge chirurgicale des pubalgies du sportif. J Traumatol Sport. 2004; 21 : 166-173.
- 3. Puig P.L., Trouve P., Savalli L., (2004). Pubalgia: from diagnosis to return to the sport field. Ann Readapt Med Phys. 2004; 47(6): 356-364.
- 4. Spinelli A. Una nuova malattia sportiva: la pubalgia degli schermitori. Orthop Trauma App Mot.1932; 4: 111.
- 5. Cugat R. Instructional Course Lecture No. 105 : Groin Pain in Soccer Players. ISAKOS Congress, May 11-16,1997, Buenos Aires, Argentina
- 6. Irschad K., Feldman L.S., Lavoi C., Lacroix V.J., Mudler D.S., Brown R.A. Operative management of "hockey groin syndrome": 12 years of experience in National Hockey League Players. Surgey ; 2001 ;130: 759-766.
- 7. Arezky N., Zerguini Y., Mekhaldi A., Zerdani S., Massen R., Bouras R. La maladie pubienne chez le sportif. Priorité au traitement médical. J Traumatol Sport. 1991 ;8 : 91-97.
- 8. Berger A. Approches diagnostiques et thérapeutique de la pubalgie du sportif. Thèse Med. 10157. Genève, 2000.
- 9. Durey A., Rodineau J. Les lésions pubiennes des sportif. Ann Med Pys. 1976; 9:282-291.
- 10. Durey A. Modifications radiologiques microtraumatiques du pubis. Micro-traumatologie du sport. Masson. 1987 ; 15:185-192.
- 11. Ekstrand J., Ringborg S. Surgery versus conservative treatment in soccer players with chronic groin pain: a prospective randomised study in soccer players. Eur J Sports Traumatol Relat Res. 2001; 23(4) 141–145.
- 12. Gibbon WW. Groin pain in professional soccer players: a comparison of England and the rest of Western Europe. Br J Sports Med. 1999; 33:435.
- 13. Gibbon WW. Groin pain in athletes. Lancet. 1999; 353:1444-1445.
- 14. Gilmore J., Groin pain in the soccer athlete: fact, fiction and treatment. Clin Sport Med. 1998; 17:787-793.
- 15. Le Gall F. La pubalgie du sportif. A propos de 214 cas. Thèse en médicine Université de Rennes, 1993.

- 16. Gal C. La pubalgia. Prevenzione e trattamento. Società Stampa Sportiva(Ed). Roma, 2000.
- 17. Orchard J., Read J.W., Verral G.M., Slavotinek J.P. Pathophysiology of cronic groin pain in the athlete. ISMJ. 2000; 1(1)134-147.
- 18. Jarvinen M., Orava S., Kuyala M. Groin pain (Adductor Syndrome). Operative Techniques in Sport Medicine. 1997; 5(3): 133-137.
- 19. Brunet B. La pubalgie, un syndrome « fourre tout ». Thèse Med. Université de Lyon, 1983.
- 20. Baril L., Caumes E., Bricaire F. Pubic pain after marathon. Lancet. 1998; 351(9103): 642.
- 21. Ross JJ., Hu LT. Septic arthritis of the pubic symphysis: a review of100 cases. Medicine (Baltimore). 2003; 82: 340-345.
- 22. Ferrario A., Monti G.B., Jelmoni G.P. Lesioni da sport del bacino e dell'anca. Pelvi, articolazione sacro-iliaca, anca. Edi Ermes. Milano, 2000.
- 23. Brunet B., Brunet-Guedj E., Genety J., Comptet JJ. A propos du traitement des pubalgies. J Traumatol Sport. 1984; 1:51-55.
- 24. Gilmore J. Groin pain in the soccer athlete: fact, fiction, and treatment. Clin Sports Med. 1998 Oct;17(4):787-93.
- 25. Renström P., Peterson L. Groin Injuries in athletes. Br J Sports Med. 1980; 14: 30-36.
- 26. Ekberg O. Inguinal herniography in adults. Radiology. 1981; 138: 31-36.
- 27. Smedberg SG., Broome AE., Gullmo A., Roos H. Herniography in athletes with groin pain. Am J Surg. 1985;149: 378-382.
- 28. Fon L.J., Spencer A.J. Sportman's hernia. Br J Surgery, 2000; 87: 545-552.
- 29. Srinivasan A., Schuricht A. Long-term follow-up of laparoscopic preperitoneal hernia repair in professional athletes. J Laparoendosc Adv Surg Tech A. 2002; 12(2):101-106.
- 30. Zoga AC., Kavanagh EC., Omar IM., Morrison WB., Koulouris G., Lopez H., Chaabra A., Domesek J., Meyers WC. Athletic pubalgia and the "sports hernia": MR imaging findings. Radiology. 2008; 247(3):797-807.
- 31. Davies AG., Clarke AW., Gilmore J., Wotherspoon M., Connell DA. Review: imaging of groin pain in the athlete. Skeletal Radiol. 2009; 39(7):629-44.
- 32. Orchard JW., Read JW., Neophyton J., Garlick D. Groin pain associated with ultrasound finding of inguinal canal posterior wall deficiency in Australian Rules footballers. Br J Sports Med. 199(, 32(2):134-9.
- 33. Bradley M., Morgan D., Pentlow B., Roe A. The groin hernia- an ultrasound diagnosis? Ann R Coll Surg Engl,. 2003; 85: 178-180.
- 34. Irshad K, Feldman LS, Lavoie C, Lacroix VJ, Mulder DS, Brown RA. Operative management of "hockey groin syndrome": 12 years of experience in National Hockey League players. Surgery. 2001; Oct;130(4):759-64.
- 35. Ziprin P., Williams P., Foster M.E. External oblique aponeurosis nerve entrapment as a cause of groin pain in athlete. Br J Surg. 1999; 86: 566-568.
- 36. Combelles F. Le repos est la phase essentielle de traitement de la pubalgie. Le Quotidien du Médicin. 1993 ; 18 : 5246.
- 37. Christel P., Djian P., Roger B., Witvoet J., Demarais Y. Apport de l'IRM dans la stratégie du traitement chirurgical des pubalgies. 1996 ; J Traumatol Sport, 13: 95-101.

- 38. Lynch SA., Renström PA. Groin injuries in sport-treatment strategies. Sports Med. 1999; 28: 137-144.
- 39. Martens M.A., Hansen L., Mulier J.C. Adductor tendinitis and musculus rectus abdominis tendinopathy. Am J Sports Med. 1987; 15: 353-356.
- 40. Ghebontni L., Roger B., Christel P., Rodineau J., Grenier P. La pubalgie du sportif: intérêt de l'IRM dans le démembrement des lésions. J Traumatol Sport. 1996 ; 13: 86-93.
- 41. Volpi P. La pubalgie: notre experience. J Traumatol Sport. 1992; 9: 53-55.
- 42. Bradshaw C, McCrory P, Bell S, Brukner P. Obturator nerve entrapment: a cause of groin pain in athletes. Am J Sports Med, 1997; 25:402–408.
- 43. Bruckner P., Bradshaw C., Mac Crory P. Obturator nerve entrapment: A cause of groin pain in athletes. Physician Sports Med. 1999; 27: 62-64.
- 44. Benazzo F., Mosconi M., Zanon G., Bertani B. Groin Pain. J. Sport Traumatol Rel Res,. 1999; 21(1): 30-40.
- 45. Christel P., Djian P., Wittvoet J. (1993). La pubalgie, un syndrome du sportif correspondant à une pathologie loco-régionale Rev Prat, 43(6): 729-732.
- 46. Nicholas S.J., Tyler T.F. Adductor muscle strains in sport. Sports Med, 2002: 5: 339-344.
- 47. Chanussot J.C., Gholzane L. Pathologie de la paroi abdominale et du carrefour pubien du sportif. Kinésithérapie Scientifique. 2003; 439:59-60.
- 48. Djian P. La pubalgie- traitement médical et chirurgical. Médicins du Sport. 1997; 9: 11-23.
- 49. Fredberg U., Kissmeyer-Nielsen P. The sports-man's hernia-fact or fiction? Scand J Med Sci Sports. 1996; 6: 201-204.
- 50. Smedberg S., & Roos H. Hockey groin syndrome. Surgery. 2002; 132(5):906-7.
- 51. Delavierre D., Rigaud J., Sibert L., Labat JJ. Symptomatic approach to referred chronic pelvic and perineal pain and posterior ramus syndrome Prog Urol. 2010; 20(12):990-4.
- 52. Albers S.L. Findings in athletes with pubalgia. Skeletal Radiol. 2001; 30:270-277.
- Omar IM,. Zoga AC., MD., Kavanagh EC., Koulouris G., Bergin D., Gopez AG., Morrison WB., Meyers, WC. Athletic Pubalgia and "Sports Hernia":Optimal MR ImagingTechnique and Findings. RadioGraphics. 2008; 28:1415–1438.
- 54. Durey A. Aspects cliniques de la pubalgie du sportif. J Traumatol Sport. 1984 ; 1 : 46-50.
- 55. Joliat G. Les déséquilibres fonctionelles pelvi-rachidiens et les souffrances du carrefour pubien du footballeur.Med et Hyg. 1986 ; 44 : 1973-1977.
- 56. Rochcongar P., & Durey A. Biomécanique de la symphyse pubienne et des articulations sacro-iliaques. Micro-traumatologie du Sport. Mass Ed. 1987 ; 4:62-67.
- 57. Morelli V., Smith V. Groin injuries in athletes. Am Family Physician. 2001; 64: 1405-1414.
- 58. Robertson BA, Barker PJ, Fahrer M, Schache AG. The anatomy of the pubic region revisited: implications for the pathogenesis and clinical management of chronic groin pain in athletes. Sports Med. 2009; 39(3):225-34.
- 59. Mardones RR., Barrientos C V., Nemtala U F., Tomic A., Salineros U M. Femoroacetabular impingement as a cause of inguinal pain. Rev Med Chil. 2010; Jan;138(1):102-8.
- 60. Engebretsen AH, Myklebust G, Holme I, Engebretsen L, Bahr R. Intrinsic risk factors for groin injuries among male soccer players: a prospective cohort study. Am J Sports Med. 2010 Oct;38(10):2051-7.
- 61. Maffey L., Emery C. What are the risk factors for groin strain injury in sport? A systematic review of the literature. Sports Med. 2007; 37(10):881-94.
- 62. Emery CA., Meeuwisse WH., Powell JW. Groin and abdominal strain injuries in the National Hockey League. Clin J Sport Med. 1999; 9(3):151-6.
- 63. Aleman KB., & Meyers MC. Mountain biking injuries in children and adolescents. Sports Med. 2010; 1; 40(1):77-90.

- 64. Braun P., Jensen S. Hip pain a focus on the sporting population. Aust Fam Phys, 2007; 36(6):406-8, 410-3.
- 65. Hölmich P., Larsen K., Krogsgaard K., Gluud C. Exercise program for prevention of groin pain in football players: a cluster-randomized trial. Scand J Med Sci Sports. 2010; 20(6):814-21.
- 66. Paajanen H., Ristolainen L., Turunen H., Kujala UM. Prevalence and etiological factors of sport-related groin injuries in top-level soccer compared to non-contact sports. Arch Orthop Trauma Surg. 2011; 131(2):261-6.
- 67. Kinchington M. Groin pain a view from below. The impact of lower extremity, function and podiatric intervention. ASPETAR Sport Med J. 2013; (2): 360-366.
- 68. Fuller CW, Dick RW., Corlette J., Schmalz R. Comparison of the incidence, nature and cause of injuries sustained on grass and new generation artificial turf by male and female football players. Part 1: match injuries. Br J Sports Med. 2007;41(Suppl I):i20–i26.
- 69. Fuller CW, Dick RW., Corlette J., Schmalz R. Comparison of the incidence, nature and cause of injuries sustained on grass and new generation artificial turf by male and female football players. Part 2: training injuries. Br J Sports Med 2007;41(Suppl I):i27–i32.
- 70. Hölmich P, Thorborg K, Dehlendorff C, Krogsgaard K, Gluud C. Incidence and clinical presentation of groin injuries in sub-elite male soccer. Br J Sports Med. 2013 Aug 27. doi: 10.1136/bjsports-2013-092627. [Epub ahead of print]
- 71. Scott AL., Renström FH. Groin injuries in sport. Sport Med. 1999; 28(2): 137-144.
- 72. Maigne R., Le syndrome de la charnière dorso-lombaire. Lombalgie basse, douleurs pseudoviscérales, pseudo-douleur de hanche, pseudotendinite des adducteurs. Sem Hop Paris. 1981; 57(11-12) : 545-554.
- 73. Smodlaka VN. Groin pain in soccer players. Phys Sport Med. 1980; 8: 57-61.
- 74. Koulouris G. Imaging review of groin pain in elite athletes: an anatomic approach to imaging findings. AJR Am J Roentgenol. 2008 Oct;191(4):962-72.
- 75. Wodecki P., Djian P., Christel P., Witvoet J. La pubalgie. Rev Rhum. 1998; 65: 109-117.
- 76. Anderson K. Hip and groin injuries in athletes. Thése Méd. Université Lyon 1, 1989.
- 77. Kremer Demuth G. La pubalgie du footballeur. Thèse Méd. Université de Strasbourg 1, 1998.
- 78. Robinson P., Salehi F., Grainger A. Cadaveric and MRI study of the musculotendinous contributions to the capsule of the symphysis pubis. AJR Am J Roentgenol2007; 188:W440–W445.
- 79. Hureibi KA., McLatchie GR. Groin pain in athletes. Scott Med J. 2010; 55(2):8-11.
- 80. Garvey JF., Read JW., Turner A. Sportsman hernia: what can we do? Herni. 2010; , 14(1):17-25.
- Holmich P., Uhrskou P., Kanstrup IL.. Effectiveness of active physical training as treatment for long-standing adductor-related groin pain in athletes: randomised trial. The Lancet. 1999; 353:439–443.
- 82. Unverzagt CA., Schuemann T., Mathisen J. Differential diagnosis of a sports hernia in a high-school athlete. J Orthop Sports Phys Ther. 2008; 38(2):63-70.
- 83. Brown RA, Mascia A, Kinnear DG, Lacroix V, Feldman L, Mulder DS. An 18-year review of sports groin injuries in the elite hockey player: clinical presentation, new diagnostic imaging, treatment, and results. Clin J Sport Med. 2008; 18(3):221-6.
- 84. Campanelli G. Pubic inguinal pain syndrome: the so-called sports hernia. Hernia. 2010; 14(1):1-4.
- 85. Kehlet H. Groin pain. Ugeskr Laeger. 2010; 6; 172(49):3393.

- 86. Ilaslan H., Arslan A., Koç ON., Dalkiliç T., Naderi S. Sacroiliac joint dysfunction. Turk Neurosurg. 2010; 20(3):398-401.
- 87. Zoga AC., Mullens FE., Meyers WC. The spectrum of MR imaging in athletic pubalgia. Radiol Clin North Am. 2010; 48(6):1179-97.
- 88. Thorborg K., Serner A., Petersen J., Madsen TM., Magnusson P., Hölmich P. Hip adduction and abduction strength profiles in elite soccer players: implications for clinical evaluation of hip adductor muscle recovery after injury. Am J Sports Med. 2011; 39(1):121-6.
- 89. Death A.B, Kirby L., Mc Millan L. Pelvic Ring Mobility: Assessment by Stress Radiograph. Arch Phys Med Rehabil. 1982; 63:204-206.
- 90. Ghebontni L, Roger B, El-khoury J, Brasseur JL, Grenier PA. MR arthrography of the hip: normal intra-articular structures and common disorders. Eur Radiol. 2000;10(1):83-8.
- 91. Lorenzini C., Sofia L., Pergolizzi FP., Trovato M. The value of diagnostic ultrasound for detecting occult inguinal hernia in patients with groin pain. Chir Ital. 2008; 60(6):813-7.
- 92. Jansen JA., Mens JM., Backx FJ., Stam HJ. Diagnostics in athletes with long-standing groin pain. Scand J Med Sci Sports. 2008; 18(6):679-90.
- 93. Jansen JA., Mens MA., Backx N. Treatment of longstanding groin pain in athletes; a systematic review. Scand J Med Sci Sports. 2008; 18:263–274.
- 94. Lejeune JJ., Rochcongar P., Vazelle F., Bernard A.M., Herry J.Y., Ramée A. Pubic pain syndrome in sportsmen: Comparison of radiographic and scintigraphic findings Eur J Nucl Med. 1984; 9: 250-253.
- 95. Zeitoun Z., Frot B., Sterin P., Tubiana J.M. Pubalgie du sportif. Ann Radiol. 1995; 38 (5): 244 254.
- 96. Palisch A., Zoga AC., Meyers WC. Imaging of athletic pubalgia and core muscle injuries: clinical and therapeutic correlation. Clin Sport Med. 2013; 427-447.
- 97. Zoga C. Imaging athletic pubalgia and core muscle injury. Relevance for sports medicine. ASPETAR Sport Med J. 2014; 1 : 58-65.
- 98. Slavotinek JP., Verral GM., Fon GT., Sage MR. Groin pain in footballers: the association between preseason clinical and pubic bone magnetic resonance imaging findings and athlete outcome. Am J Sport med. 2005; 33. 894-899.
- 99. Rodriguez C., Miguel A., Lima H. Osteitis pubis syndrome in the professional soccer athlete: a case report. J Athl Train. 2001; 36:437–40.
- 100. Wollin M., Lovell G. Osteitis pubis in four young football players: a case series demonstrating successful rehabilitation. Physical Therapy Sport; 2006; 7:53–60.
- 101. Holt M.A., Keene J.S., Graf B.K., Helwig D.C. Treatment of Osteitis Pubis in Athletes; Results of Corticoid Injections. Am J Sports Med. 1995; 23 (5): 601-606.
- 102. Fournier JY., Richon CA. Revue critique de 25 patients traités pour pubalgie par myorraphie inguinale (opération de Nesovic). Helv Chir Acta. 1992; 59: 775-778.
- 103. Weir A Jansen JA., Mens MA., Backx N. Treatment of longstanding groin pain in athletes; a systematic review. Scand J Med Sci Sports. 2008; 18:263–274.
- 104. Machotka Z., Kumar S., Perraton LG. A systematic review of the literature on the effectiveness of exercise therapy for groin pain in athletes. Sports Med Arthrosc Rehabil Ther Technol. 2009; 31;1(1):5.
- 105. Jansen JA., van de Port IG., Van de Sande HB., Tol JL., Backx FJ. Manual or exercise therapy for long-standing adductor-related groin pain: A randomised controlled clinical trial. Man Ther. 2010; 15. 72-76.
- 106. Verrall GM., Slavotinek JP., Fon GT. Outcome of conservative management of athletic chronic groin injury diagnosed as pubic stress injury. Am J Sports Med. 2007; 35:467–74.

- 107. Baquie P. Groin pain. Austral Family Physician. 2000; 29:158-160.
- 108. Batt ME., Mc Shane JM., Dillingham MF Osteitis pubis in collegiate football players. Med Sci Sports Exerc. 1995; 27 (5): 629-633.
- 109. Anderson K, Strickland SM, Warren R. Hip and groin injuries in athletes. Am J Sports Med, 2001; 29:521–533.
- 110. Gullmo A. Herniography: the diagnosis of hernia in the groin and incompetence of the pouch of Douglas and pelvic floor. Acta Radiol Suppl. 1980; 361:1–76.
- 111. Bax T, Sheppard BC, Crass RA. Surgical options in the management of groin hernias. Am Fam Physician. 1999; 59:893–906.
- 112. Ahumada LA, Ashruf S, Espinosa-de-los-Monteros A, Long JN, de la Torre JI, Garth WP, Vasconez LO. Athletic pubalgia: definition and surgical treatment. Ann Plast Surg. 2005; 55(4):393-6.
- 113. Kachingwe AF., Grech S. Proposed algorithm for the management of athletes with athletic pubalgia (sports hernia): a case series. J Orthop Sports Phys Ther. 2008; 38(12):768-81.
- 114. Muschaweck U., Berger L. Minimal Repair technique of sportsmen's groin: an innovativeopen-suture repair to treat chronic inguinal pain. Hernia. 2010; 14:27–33.
- 115. Nicholson J., Scott M. Conjoint tendon disruption: redefining and recognizing "Gilmore's groin " a review of 1200 cases. Hernia. 2012; 16: 143-240.
- 116. Polglase AL., Frydman GM., Farmer KC. Inguinal surgery for debilitating chronic groin pain in athletes. Med J Aust. 1991; 155(10):674–677.
- 117. Hackney RG The sports hernia: a cause of chronic groin pain. Br J Sports Med. 1993; 27(1):58–62.
- Ingoldby CJ. Laparoscopic and conventional repair of groin disruption in sportsmen. Br J Surg. 1997; 84(2):213–215.
- 119. Farber AJ., & Wilckens JH. Sports hernia: diagnosis and therapeutic approach. J Am Acad Orthop Surg. 2007; 15(8):507–514.
- 120. Moeller JL. Sportsman's hernia. Curr Sports Med Rep. 2007; 6(2):111–114.
- 121. Caudill P, Nyland J, Smith C, Yerasimides J, Lach J. Sports hernias: a systematic literature review. Br J Sports Med. 2008; 42(12):954–964.
- 122. Susmallian S., Ezri T., Elis ., Warters R., Charuzi I., Muggia-Sullam M. Laparoscopic repair of "sportman's hernia" in soccer players as treatment of chronic inguinal pain. Med Sci Monit. 2004; 10(2): 52-54.
- 123. Peeters E., Spiessens C., Oyen R., De Wever L., Vanderscheren D., Pennickx F., Miserz M. Laparoscopic inguinal hernia repair in man with lightweight meshes may significantly impair sperm motility: a randomized control trial. Ann Surg. 2010; 252(2):240-6.
- 124. Mann CD., Sutton C. D., Garcea G. The inguinal release procedure for groin pain : initial experience in 73 sportsmen/women. Br J Sports Med. 2009; 43: 579-583.
- 125. Azurin DJ, Go LS, Schuricht A, McShane J, Bartolozzi A Endoscopic preperitoneal herniorrhaphy in professional athletes with groin pain. J Laparoendosc Adv Surg Tech. 1997; 7(1):7–12.
- 126. Kumar A., Doran J., Batt ME, Nguyen-Van-Tam JS., Beckingham IJ. Results of inguinal canal repair in athletes with sports hernia. J R Coll Surg Edinb. 2002; 47(3):561– 565.
- 127. Kluin J., Den Hoed PT., van Linschoten R., IJzerman JC., Van Steensel CJ. Endoscopic evaluation and treatment of groin pain in the athlete. Am J Sports Med. 2004 ; 32(4):944–949.

- 128. Genitsaris M., Goulimaris I., Sikas N. Laparoscopic repair of groin pain in athletes. Am J Sports Med. 2004; 32(5):1238–1242.
- 129. Edelman DS, Selesnick H. "Sports" hernia: treatment with biologic mesh (Surgisis): a preliminary study. Surg Endosc . 2006; 20(6):971–973.
- 130. Van Veen RN., De Baat P., Heijboer MP., Kazemier G., Punt BJ., Dwarkasing RS., Bonjer HJ., van Eijck CH. Successful endoscopic treatment of chronic groin pain in athletes. Surg Endosc. 2007; 21(2):189–193.
- 131. Van Der Donckt K., Steenbrugge F., Van Den Abbeele K., Verdonk R., Verhelst M. Bassini's hernia repair and adductor longus tenotomy in the treatment of chronic groin pain in athletes. Acta Orthop Belg. 2003; 69(1): 35-41.
- 132. Muschaweck U. Umbilical and epigastric hernia repair. Surg Clin North Am. 2003; 83(5):1207-21.
- 133. Avtan L, Avci C, Bulut T, Fourtanier G. Mesh infections after laparoscopic inguinal hernia repair. Surg Laparosc Endosc. 1997; 7(3):192–195.
- 134. Bodenbach M, Bschleipfer T, Stoschek M, Beckert R, Sparwasser C. Intravesical migration of a polypropylene mesh implant 3 years after laparoscopic transperitoneal hernioplasty. Urologe. 2002; 41(4): 366–368.
- 135. Lange B., Langer C., Markus PM., Becker H. Mesh penetration of the sigmoid colon following a transabdominal preperitoneal hernia repair. Surg Endosc. 2003; 17(1):157.
- 136. Peiper C., Junge K., Klinge U., Strehlau E., Ottinger A., Schumpelick V. Is there a risk of infertility after inguinal mesh repair? Experimental studies in the pig and the rabbit. Hernia. 2006; 10(1):7–12.
- 137. Shin D., Lipshultz LI., Goldstein M., Barme' GA., Fuchs EF., Nagler HM., McCallum SW., Niederberger CS., Schoor RA., Brugh VM. Honig SC. Herniorrhaphy with polypropylene mesh causing inguinal vasal obstruction: a preventable cause of obstructive azoospermia. Ann Surg. 2005; 241(4):553–558.
- 138. Akermark C., Johansson C. Tenotomy of the adductor longus tendon in the treatment of chronic groin pain in athletes. Am J Sports Med. 1992; 20:640–643.
- 139. Atkinson HD., Johal P., Falworth MS., Ranawat VS., Dala-Ali B., Martin DK. Adductor tenotomy: its role in the management of sports-related chronic groin pain. Arch Orthop Trauma Surg. 2010; 130(8): 965-70.
- 140. Lohrer H., Nauck T. Proximal adductor longus tendon tear in hight level athletes. A report of three cases. Sportverletz Sportschaden. 2007; 21(4):190-4.
- 141. Robertson IJ., Curran C., McCaffrey N., Shields CJ., McEntee GP. Adductor tenotomy in the management of groin pain in athletes. Int J Sports Med. 2011; 32(1):45-8.
- 142. Garvey JF. Chronic athletic groin pain. One surgeon's approach. ASPETAR Sport Medicine Journal. 2012; 1: 24-27.
- 143. Meyers WC., Lanfranco A., Castellanos A. Surgical management of chronic lower abdominal and groin pain in high-performance athletes. Curr Sports Med Rep. 2002; 1:301– 305.
- 144. Kunduracioglu B., Yilmaz C., Yorubulut M., Kudas S. Magnetic resonance findings of osteitis pubis. J Magn Reson Imaging. 2007; 25: 535-539.
- 145. Hölmich P. Groin pain in football players. A systematic diagnostic approach. ASPETAR Sport Med J. 2013, 2: 192- 196.
- 146. Gokhale S. Three-dimensional sonography of muscle hernias. J Ultrasound Med, 2007; 26:239–242.
- 147. Mellado JM., Perez del Palomar L. Muscle hernias of the lower leg: MRI findings. Skeletal Radiol. 1999; 28:465–469.

- 148. Overdeck KH., Palmer WE. Imaging of hip and groin injuries in athletes. Semin Musculoskelet Radiol. 2004; 8:41–55.
- 149. Morelli V., Weaver V. Groin injuries and groin pain in athletes: part 2. Prim Care. 2005; 32:185–200.
- 150. Mason JB. Acetabular labral tears in the athlete. Clin Sports Med. 2001; 20: 779-790.
- 151. Huffman GR., Safran M. Tears of the acetabular labrum in athletes: diagnosis and treatment. Sports Med Arth Rev. 2002; 10: 141-150.
- 152. Philippon MJ. New frontiers in hip arthroscopy: the role of arthroscopic hip labral repair and capsulorrhaphy in the treatment of hip disorders. Instr Course Lect. 2006; 55:309–316.
- 153. Dorfmann H., Boyer T. Arthroscopy of the hip: 12 years of experience. Arthroscopy. 1999; 15: 67-72.
- 154. Byrd JWT., Jones KS. Prospective analysis of hip arthroscopy with 2-year follow-up. Arthroscopy. 2000; 16: 578-587.
- 155. O'Leary JA., Berend K., Vail TP. The relationship between diagnosis and outcome in arthroscopy of the hip. Arthroscopy. 2001; 17: 181-188.
- 156. McCarthy JC., Busconi B. The role of hip arthroscopy in the diagnosis and treatment of hip disease. Can J Surg. 1995; 38 Suppl 1: S13-S17.
- 157. Brukner PD., Crossley KM., Morris H., Bartold SJ., Elliott B. Recent advances in sports medicine. MJA. 2006; 184 (4): 188-193.
- 158. Brittenden J., Robinson P. Imaging of pelvic injuries in athletes. Br J Radiol. 2005; 78: 457–468.
- 159. Blankenbaker DG., Tuite MJ. The painful hip: new concepts. Skeletal Radiol. 2006; 35(6):352–370.
- 160. Cantwell CP, Obyrne J, Eustace S. Current trends in treatment of osteoid osteoma with an emphasis on radiofrequency ablation. Eur Radiol. 2004; 14:607–617.
- 161. Ghanem I. The management of osteoid osteoma: updates and controversies. Curr Opin Pediatr. 2006; 18:36–41.
- 162. Harvey G., Bell S. Obturator neuropathy: an anatomic perspective. Clin Orthop Relat Res. 1999; 363:203–211.